

International Journal of Current Research in Life Sciences Vol. 4, No. 6, pp. 218-220, June, 2015



www.ijcrls.com

Full Length Research Article

Twelve-year follow-up of a Treatment with Implant-Retained Dental Prostheses in a patient with Sjogren's syndrome: A clinical report

¹Miremadi, S. A. and ^{2,} *Babaei, M.

¹Department of Periodontics, Faculty of Dentistry, Tehran University of Medical Science, Tehran, IR Iran ²Department of Periodontics, Faculty of Dentistry, Zanjan University of Medical Science, Zanjan, IR Iran

Accepted 27th May, 2015; Published Online 30th June, 2015

ABSTRACT

This 12-year study evaluated the implant survival rate, prosthetic maintenance in a patient with sjogren syndrome who received implant supported prosthesis. A 58-year-old female with secondary sjogren syndrome was received 12 implants in both the maxilla and mandible. Panoramic radiographic was taken after implant placement. At 12 years, all implants remained osseointegrated. Plaque index scores showed improvement in oral hygiene during the first year.

Conclusions: The 12-year study showed that, despite long-term use of corticoids, favorable implant survival rate can be achieved in patients with sjogren syndrome.

Key words: Dental Implants, Fixed Prosthesis, Implant-Supported Prosthesis, Osseointegration, Patient Satisfaction Sjögren Syndrome.

INTRODUCTION

sjogren syndrome is a chronic, systematic autoimmune disorder That mainly affects the lacrimal and salivary glands and leads to xerostomia and keratoconjunctivitis sicca (By Brad Neville et al., 2008; Fox et al., 1984). Although it may involve the skin and many organ systems (thyroid, lung, kidney, ect) and other mucosa (nose, trachea, vagina) (Martin Greenberg et al., 2008). When the condition happens without association with other autoimmune diseases, it is classified as primary sjogren syndrome. When it is in conjuction with other autoimmune disorders (rheumatoid arthritis, systemic lupus erythematosus), it is termed secondary sjogren syndrome (Yamamoto et al., 2003; Soto-Rojas et al., 2002). The involvement of salivary glands and consequently the deficient production of saliva in patients with sjogren syndrome affect their oral environment. Oral manifestations include xerostomia as a result of decreased salivary secretions, dry, dirty, erythematous tongue, rampant caries, enlarged salivary gland; increased incidence of candidiasis³. The xerostomia associated with sjogren syndrome causes severe difficulty wearing of removable dentures. In this situation, burning mucous membrane, oral infection and poor denture retention is often observed (Bertram et al., 1967; Scully et al., 1986; Vissink et al., 1986 and Daniels et al., 1992). The problems adversely affects patient quality of life (Candel-Marti et al., 2011). Few investigators have proposed that unpleasant feeling can decrease in prostheses with artificial

Department of Periodontics, Faculty of Dentistry, Zanjan University of Medical Science, Zanjan, IR Iran.

l saliva reservoirs (Isidor *et al.*, 1999). Some authors reported a high percentage of success in patients suffering from SS with implant-supported prostheses (Binon *et al.*, 1993; Payne *et al.*, 1997). The purpose of the present report is to evaluate the outcome of treatment with implant- retained prostheses with sjogren syndrome.

METHOD AND MATERIALS

A 57-year-old woman was referred to the private office due to crown bridges loosen and multiple cervical caries in maxillary arch in November 2001. She had secondary sjogren syndrome over 9 years. She suffered from dry mouth and dry eyes and parotid swelling. The patient had experienced symptom of xerostomia and xerophthalmia when she was 20 years old (Fig 1). Although sjogren syndrome was diagnosed when a rheumatologist discovered rheumatoid arthritis. Also, the disease had involved lung. She has received symptomatic treatment (salivary substitutes, artificial tears) and systemic corticosteroids. She had edentulous mandible and seek implant treatment plane. A panoramic radiography was taken from the patient and availableteeth was extracted due to severe caries. 3months after tooth extraction, 6Straumann® implants were placed in each arch. Initial postoperative healing was uneventful. She did not use temporary prosthesis .No implants were lost during the healing period. Four months later, abutments were connected to the implants and a fixed supported prosthesis were constructed. The patient was seen on a regular recall basis, alternating 3-month in first year and then schedule changed to an alternating 6-month recall (Fig 2).

^{*}Corresponding author: Babaei, M.,

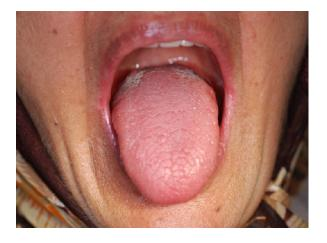

Fig. 1. Reddened and atrophic appearance of tongue due to chronic dry mouth condition

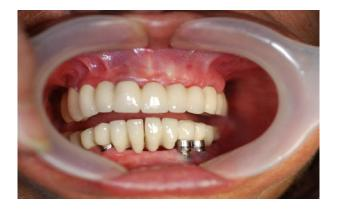

Fig. 2. Rehabilitation with maxillary and mandibular implantretained fixed prosthesis

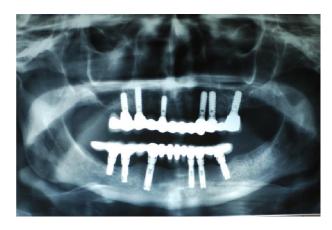

Fig. 3. Radiographs were made 6 years After reconstruction

RESULTS

A 57 year-old female with secondary sjogren syndrome was referred to our office because of the failled prosthesis in the maxillary arch. It was planned that each arch received 6 implants and a fixed prosthesis. All implants were found to be clinically osseointegrated at the abutment connection and during the prosthetic treatment period. The patient was given oral hygiene instructions. The patient satisfied with her prosthesis. Also, she reported favorable self-confident because she could chew all types of food and speech easily. Although dryness of the mouth or the eyes was present. In our case

report, on the other hand, none of the implants has failed; neither during the recovery phase nor in the first year of loading. During the 12-year follow up, 3abutment screws became loose.

DISCUSSION

The significant oral problems of sjogren syndrome include xerostomia, buring oral mucosa, rampant caries, oral candidal infections¹⁰. Increasing rate of dental caries leads to need of oral rehabilitation appliances. Edentulous patients with sjogren syndrome often suffer from conventional removable dentures and may complain about reduced denture retention (Niedermeier *et al.*, 1992) and buring mucosa (Bertram *et al.*, 1967; Vissink *et al.*, 1986 and By Brad Neville *et al.*, 2008) Xerostomia predisposes the patient to candidal infection and difficulties on swallowing (Kamagata-Kiyoura *et al.*, 2004; Logemann *et al.*, 2003).

It seems that placement of implant-supported prostheses provide advantages for patient with sjogren syndrome (Niedermeier et al., 1992). However few investigations have yet been addressed on results of dental implants in patients with Sjögren syndrome and to some extent, the success rates of the implants varied. Binon (Binon et al., 1993) treated a sjogren syndrome' patient with implant-retained fixed prosthesis. The implants and prosthesis have remained stable and without any complications after 13 years. Isidor et al.11 showed lack of osteointegration in 7 of the 54 implants positioned in patient with sjogren syndrome and 2 implants lost during the following 2 years of loading. The patients reported considerably increased prosthetic comfort and function compared to the situation before treatment. Whereas in the study by Payne (Bertram et al., 1967), 26 implants were positioned in 3patients with sjogren syndrome. They found lack of osteointegration in 2implants at abutment connection and limplant loss after 2 years of function. Spinato et al (Payne et al., 1997) in a clinical report indicated that a patient with Sjogren syndrome was treated successfully with an implant-retained fixed prosthesis. Howbeit the case was followed only first year of loading. In our case report, on the other hand, none of the implants has failed; neither during the recovery phase nor in the first year of loading. In addition, no significant peri-implant bone loss has revealed radiographically.

It seems that prolonged use of corticosteroid may not affect the implants in this patient. Also some reported that systemic administrations of glucocorticoid are а relative contraindication to implant placement (Adell et al., 1992), but the effect has not been clearly demonstrated (Keller et al., 2004). In our case report, the patient declared comfort, satisfaction of function and esthetic with implant treatment. This is in agreement with other studies (Isidor et al., 1999; Binon et al., 1993). Even in patients whose present conditions precluded optimal number of implants, fabricated prosthesis improved patient satisfaction (Isidor et al., 1999). Although placement of oral implant in sjogren syndrome have been regarded as relative contraindications (Spiekermann et al., 1995) but some investigators reported favorable results of implant treatment with sjogren syndrome (Isidor et al., 1999; Binon et al., 1993; Payne et al., 1997; Payne et al., 1997; Spinato et al., 2010). The results of 12-year follow up in our study demonstrated that oral rehabilitation with a fixed prosthesis in both arch over 6 Implants in sjogren patient had favorable survival rate.

REFERENCES

- Adell, R. The surgical principal of osseointegration. In: Worthington P, Branemark P-I, eds. Advanced osseointegration surgery. Applications in the maxillofacial region. Chicago: Quintessence1992:94 -107
- Bertram, U. Xerostomia. 1967. Clinical aspects, pathology and pathogenesis. Acta Odontol Scand; 25(suppl 49): 1–126.
- Bertram U. Xerostomia, 1967. Clinical aspects, pathology and pathogenesis. Acta Odontol Scand; 25(suppl 49): 1–126.
- Binon PP, Fowler CN. 1993. Implant-supported fixed prosthesis treatment of a patient with Sjögren's syndrome: A clinical report. *Int J Oral Maxillofac Implants*; 8:54–58.
- By Brad Neville, DDS, Douglas D. Damm, DDS, Carl M. Allen, DDS, MSD and Jerry 2008. Bouquot, DDS, MSD oral and Maxillofacial pathology, 3rd Edition, chap 11,page466-467 Saunders; 3 edition (June 25)
- Candel-Marti ME, Ata-Ali J, Peñarrocha-Oltra D, Peñarrocha-Diago M, Bagán JV. 2011. Dental Dental implants in patients with oral mucosal alterations: An update Med *OralPatol Oral Cir Bucal*. Sep 1;16(6):e787-93.
- Daniels TE, Fox PC. 1992. Salivary and oral components of Sjögren's syndrome. *Rheum Dis Clin North Am*;18: 571–589.
- Daniels TE, Fox PC. 1992. Salivary and oral components of Sjögren's syndrome. Rheum *Dis Clin North Am*; 18: 571–589.
- Fox RI, Howell FV, Bone RC, *et al.* 1984. Primary Sjögren syndrome: clinical andimmunopathologic features. Semin Arthritis Rheum.;14:77–105.
- Isidor F, Brøndum K, Hansen HJ, Jensen J, Sindet-Pedersen S. 1999. Outcome of treatment with implant-retained dental prostheses in patients with Sjögren syndrome. Int J Oral Maxillofac Implants. Sep-Oct; 14(5):736-43
- Kamagata-Kiyoura Y, Abe S, Yamaguchi H, Nitta T. 2004. Protective effects of human saliva on experimental murine oral candidiasis. *J Infect chemother*; 4:253-255.
- Keller JC, Stewart M, Roehm M, Scheider GB. 2004. Osteoporosis-like boneconditions affect osseointegration of implants. Int J Oral Maxillofac Implants; 19:687-94.

- Logemann JA, Pauloski BR, Rademaker AW, et al. 2003. Xerostomia: 12-month changes in saliva production and its relationship to perception and performance of swallow function, oral intake, and diet after chemoradiation. Head Neck; 25:432-437.
- Martin Greenberg, Michael Glick, Jonathan A. Ship 2008, Burket's Oral Medicine, 11th Edit, chap8, page211-213, pmph usa; 11 edition (February 1)
- Niedermeier WH, Kramer R. 1992. Salivary secretion and denture retention. *J Prosthet Dent*; 67:211–216.
- Payne AG, Lownie JF, Van Der Linden WJ. 1997. Implantsupported prostheses in patients with Sjögren's syndrome: A clinical report on three patients. Int J Oral Maxillofac Implants; 12:679–685.
- Payne AG, Lownie JF, Van Der Linden WJ. Alan Graham. 1997. Implant-Supported Prostheses in Patients With Sjögren's Syndrome: A Clinical Report on Three Patients. Int J Oral Maxillofac Implants. Sep-Oct; 12(5):679-85.
- Scully C. 1986. Sjögren's syndrome: Clinical and laboratory features, immunopathogenesis, and management. Oral Surg Oral Med Oral Pathol; 62:510–523.
- Soto-Rojas AE, Kraus A 2002: The oral side of Sjögren syndrome. Diagnosis and treatment. A Review. *Arch Med Res*; 2:95-106.
- Spiekermann H. 1995. Prerequisites. Patient selection: General and medical contraindications. In: Rateitschak KH, Wolf HF (eds). Color Atlas of Dental Medicine. Implantology. New York: Thieme, 3–10.
- Spinato S, Soardi CM, Zane AM. 2010. A mandibular implant-supported fixed complete dental prosthesis in a patient with Sjogren syndrome: case report. Implant Dent. Jun; 19(3):178-83. doi: 10.1097/ID.0b013e3181dbe081.23
- Adell R. 1992. The surgical principal of osseointegration. In: Worthington P, Brånemark P-I (eds). Advanced Osseointegration Surgery Application in the Maxillofacial Region. Chicago: Quintessence,: 94–107.
- Vissink A, Panders AK, 1986. 's Gravenmade EJ, Vermey A. Treatment of oral symptoms in Sjögren's syndrome. Scand *J Rheumatol*; 61(suppl):270–273.
- Vissink A, Panders AK, Gravenmade EJ, Vermey A. 1986. Treatment of oral symptoms in Sjögren's syndrome. Scand *J Rheumatol*; 61(suppl):270–273.
- Yamamoto K: 2003. Pathogenesis of Sjögren's syndrome. Autoimmun Rev; 1:13-8.
